



THE UNIVERSITY *of* EDINBURGH

Edinburgh Research Explorer

Manganese-enhanced magnetic resonance imaging in dilated cardiomyopathy and hypertrophic cardiomyopathy

Citation for published version:

Spath, N, Singh, T, Papanastasiou, G, Kershaw, L, Baker, AH, Janiczek, RL, Gulsin, GS, Dweck, MR, McCann, GP, Newby, DE & Semple, SIK 2020, 'Manganese-enhanced magnetic resonance imaging in dilated cardiomyopathy and hypertrophic cardiomyopathy', *European Heart Journal - Cardiovascular Imaging*. <https://doi.org/10.1093/ehjci/jeaa273>

Digital Object Identifier (DOI):

[10.1093/ehjci/jeaa273](https://doi.org/10.1093/ehjci/jeaa273)

Link:

[Link to publication record in Edinburgh Research Explorer](#)

Document Version:

Publisher's PDF, also known as Version of record

Published In:

European Heart Journal - Cardiovascular Imaging

General rights




Copyright for the publications made accessible via the Edinburgh Research Explorer is retained by the author(s) and / or other copyright owners and it is a condition of accessing these publications that users recognise and abide by the legal requirements associated with these rights.

Take down policy

The University of Edinburgh has made every reasonable effort to ensure that Edinburgh Research Explorer content complies with UK legislation. If you believe that the public display of this file breaches copyright please contact openaccess@ed.ac.uk providing details, and we will remove access to the work immediately and investigate your claim.



Manganese-enhanced magnetic resonance imaging in dilated cardiomyopathy and hypertrophic cardiomyopathy

N.B. Spath^{1,2,3,*†}, T. Singh^{1,2,3†}, G. Papanastasiou^{1,3} , L. Kershaw^{3,4} ,
A.H. Baker¹, R.L. Janiczek⁵, G.S. Gulsin⁶, M.R. Dweck^{1,2,3}, G. McCann⁶ ,
D.E. Newby^{1,2,3}, and S.I. Semple^{1,3}

¹BHF/University Centre for Cardiovascular Science, University of Edinburgh, Edinburgh, EH16 4SA, UK; ²Edinburgh Heart Centre, Royal Infirmary of Edinburgh, Edinburgh, EH16 4SB, UK; ³Edinburgh Imaging, University of Edinburgh, Edinburgh, EH16 4TJ, UK; ⁴Centre for Inflammation Research, University of Edinburgh, Edinburgh, EH16 4TJ, UK; ⁵Department of Clinical Imaging, GlaxoSmithKline, Gunnels Wood Road, Stevenage, Hertfordshire, SG1 2NY, UK; and ⁶Department of Cardiovascular Sciences, University of Leicester, NIHR Leicester Biomedical Research Centre, Glenfield Hospital, Leicester, LE3 9QP, UK

Received 1 July 2020; editorial decision 15 September 2020; accepted 17 September 2020

Aims

The aim of this study is to quantify altered myocardial calcium handling in non-ischaemic cardiomyopathy using magnetic resonance imaging.

Methods and results

Patients with dilated cardiomyopathy ($n = 10$) or hypertrophic cardiomyopathy ($n = 17$) underwent both gadolinium and manganese contrast-enhanced magnetic resonance imaging and were compared with healthy volunteers ($n = 20$). Differential manganese uptake (K_i) was assessed using a two-compartment Patlak model. Compared with healthy volunteers, reduction in T1 with manganese-enhanced magnetic resonance imaging was lower in patients with dilated cardiomyopathy [mean reduction 257 ± 45 (21%) vs. 288 ± 34 (26%) ms, $P < 0.001$], with higher T1 at 40 min (948 ± 57 vs. 834 ± 28 ms, $P < 0.0001$). In patients with hypertrophic cardiomyopathy, reductions in T1 were less than healthy volunteers [mean reduction 251 ± 86 (18%) and 277 ± 34 (23%) vs. 288 ± 34 (26%) ms, with and without fibrosis respectively, $P < 0.001$]. Myocardial manganese uptake was modelled, rate of uptake was reduced in both dilated and hypertrophic cardiomyopathy in comparison with healthy volunteers (mean K_i 19 ± 4 , 19 ± 3 , and 23 ± 4 mL/100 g/min, respectively; $P = 0.0068$). In patients with dilated cardiomyopathy, manganese uptake rate correlated with left ventricular ejection fraction ($r^2 = 0.61$, $P = 0.009$). Rate of myocardial manganese uptake demonstrated stepwise reductions across healthy myocardium, hypertrophic cardiomyopathy without fibrosis and hypertrophic cardiomyopathy with fibrosis providing absolute discrimination between the healthy myocardium and fibrosed myocardium (mean K_i 23 ± 4 , 19 ± 3 , and 13 ± 4 mL/100 g/min, respectively; $P < 0.0001$).

Conclusion

The rate of manganese uptake in both dilated and hypertrophic cardiomyopathy provides a measure of altered myocardial calcium handling. This holds major promise for the detection and monitoring of dysfunctional myocardium, with the potential for early intervention and prognostication.

Keywords

manganese-enhanced magnetic resonance imaging • MEMRI • non-ischaemic cardiomyopathy

*Corresponding author. Tel: +44 (0) 131 242 6427. E-mail: nick.spath@ed.ac.uk

†These authors contributed equally to this work.

© The Author(s) 2020. Published by Oxford University Press on behalf of the European Society of Cardiology.

This is an Open Access article distributed under the terms of the Creative Commons Attribution Non-Commercial License (<http://creativecommons.org/licenses/by-nc/4.0/>), which permits non-commercial re-use, distribution, and reproduction in any medium, provided the original work is properly cited. For commercial re-use, please contact journals.permissions@oup.com

Downloaded from <https://academic.oup.com/enjicimaging/advance-article/doi/10.1093/enjic/jeaa273/5983866> by guest on 03 December 2020

Serum haematocrit measured on the day of scanning was used to calculate extracellular volume.

Manganese-enhanced magnetic resonance imaging

Manganese-enhanced magnetic resonance imaging was achieved using intravenous infusion of manganese dipyradoxyl diphosphate [$5\mu\text{mol/kg}$ (0.1 mL/kg) at 1 mL/min ; Exova SL Pharma, Wilmington, DE, USA]. T1 mapping was performed pre-contrast with full short-axis shortened modified Look-Locker inversion recovery stack as above ([Supplementary data online, Figure S1](#)). For patients, a single short-axis slice was identified by the supervising cardiologist, guided by the late gadolinium enhancement, native T1 maps and cine images to represent hypertrophied myocardium. For patients with hypertrophic cardiomyopathy, regions of maximal hypertrophy and fibrosis were selected and for dilated cardiomyopathy, a mid-ventricular short-axis slice was selected. A single short-axis T1 mapping was then performed at this slice location every 2.5 min for 40 min after starting contrast infusion, at which point a full short-axis shortened modified Look-Locker inversion recovery stack was repeated post-contrast ([Supplementary data online, Figure S1](#)). For healthy volunteers, a mid-ventricular slice was chosen for serial T1 mapping after manganese dipyradoxyl diphosphate infusion. Heart rate and blood pressure were measured for the duration of the scans.

Image analysis

All analysis of T1 maps, late-gadolinium enhancement and cine-derived volumetric and functional sequences was performed using Circle CVI (Circle Cardiovascular Imaging, CVI42 v5.3.6, Calgary, Canada) as described previously.¹⁰ The operator was blinded to patients details and manganese-enhanced images were analysed separately from late-gadolinium images.

Kinetic modelling

Functional impairment by reduced calcium-channel activity was assessed on manganese-enhanced magnetic resonance imaging T1 maps. To quantify change in T1 over time, regions of interest were drawn in areas of pathological myocardium applied to all slices from 0 to 40 min. In patients with hypertrophic cardiomyopathy, regions of interest were drawn in regions of macroscopic fibrosis by late gadolinium enhancement as well as pathologically hypertrophied myocardium without clear fibrosis and non-hypertrophied non-fibrosed myocardium. For patients with dilated and diabetic cardiomyopathy, regions of interest were drawn in the mid-ventricular septal segments.

In brief, the model consists of (i) a reversible compartment (v_e), comparable to intravascular and interstitial space and (ii) an irreversible compartment (v_i) where irreversible accumulation of the contrast agent is anticipated, comparable to the intracellular space. The arterial concentration (derived from blood pool T1) represents contrast agent delivery into myocardial tissue and constitutes the arterial input function (Supplementary data online, [Figure S2](#)).

Skjöld *et al.*²¹ have previously derived a Patlak model adaptation for cardiac manganese-enhanced magnetic resonance imaging, demonstrating an apparent unidirectional influx constant (K_i) for the transfer of manganese from plasma to irreversible compartments (v_i) can be measured using Eq. (1):

$$\frac{C_t(t)}{C_a(t)} = Ki \frac{\int_0^t C_a(\tau) d\tau}{C_a(t)} + v_e \quad (1)$$

where C_t and C_a are the manganese concentration in myocardial tissue and blood pool (arterial input function) respectively. This expression is equivalent to the Patlak formulation²² and describes that if a contrast medium is irreversibly trapped in the tissue within the imaging time frame,

the instantaneous tissue concentration divided by the instantaneous arterial concentration plotted against the integrated arterial concentration divided by the instantaneous arterial concentration, will result in linearization of the data. The gradient of this line represents the apparent unidirectional influx constant K_i , which in turn equals:

$$K_i = \frac{k_1 \times k_3}{k_2 + k_3} \quad (2)$$

where k_1 , k_2 , and k_3 are the individual rate constants of the compartmental model presented (Supplementary data online, Figure S2). To derive the manganese concentrations C_t and C_a as a function of time to be used in Eq. (1), the following equation was used:

$$R_1(t) = R_1(0) + r_1 C(t) \quad (3)$$

where $R_1 = 1/T_1$, $R_{1f}(0)$ is the native longitudinal relaxation rate and $R_{1f}(t)$ is the longitudinal relaxation rate at time t of manganese contrast enhancement, r_1 is the relaxivity and $C(t)$ is the concentration of the contrast agent at time t . Using Eq. (3), C_t and C_a were calculated for each successive T_1 map derived in the tissue and blood pool before, during and after contrast infusion for the 40 min period of the manganese-enhanced magnetic resonance imaging protocol (Supplementary data online, Figure S1). The Patlak model employed here has previously been shown as an effective method of estimating intracellular influx of manganese in the context of imaging with MnDPDP in the same dose and formulation used in the present study.^{21,22}

Contrast kinetics modelling was performed using in-house software²⁰ developed in Matlab (Version R2016a, MathWorks Inc., Natick, MA, USA) based on a two-compartment model identical to that previously applied to cardiac manganese-enhanced magnetic resonance imaging with manganese dipyrrodoxyl diphosphate.²¹

Statistical analysis

All statistical analysis was performed with GraphPad Prism (GraphPad Software v8.0.2, San Diego, CA, USA). Continuous data were assessed for normality using the D'Agostino-Pearson test. Categorical baseline variables were compared using Fisher's exact test. Values are mean \pm standard deviation unless otherwise stated. To compare cardiac function and change in myocardial manganese uptake in patients and healthy volunteers, volumetric assessment, and parametric mapping values were compared using paired or unpaired *t*-tests, Wilcoxon or Mann-Whitney tests, and analysis of variance and co-variance or Kruskal-Wallis tests as appropriate. Statistical significance was taken as two-sided $P < 0.05$.

Results

Ten patients with non-ischaemic dilated cardiomyopathy and 20 patients with hypertrophic cardiomyopathy were recruited. Three patients in the hypertrophic cardiomyopathy cohort withdrew (two had claustrophobia and one developed high degree atrioventricular block prior to infusion), leaving 17 who completed the study protocol. A cohort of 20 healthy volunteers was used as a contemporaneous control group (Table 1).²³ All patients completed late gadolinium-enhanced and manganese-enhanced magnetic resonance imaging scans, at least 48 h apart.

Most patients had idiopathic non-ischaemic dilated cardiomyopathy, with three with history of familial dilated cardiomyopathy. Over half of patients with hypertrophic cardiomyopathy had genetic testing with seven gene positive cases. The patient groups were older than healthy volunteers but were well matched for gender and body mass index (Table 1). Patients had higher left ventricular mass index and

Table 1 Baseline clinical characteristics of study participants

	Healthy volunteers (n = 20)	Patients with non-ischaemic cardiomyopathy (n = 27)	
		Dilated cardiomyopathy (n = 10)	Hypertrophic cardiomyopathy (n = 17)
Male	13 (65)	6 (60)	10 (59)
Age (years)	42 ± 11	57 ± 10	65 ± 7
Body-mass index (kg/m ²)	26.0 ± 2.9	28.1 ± 3.1	29.1 ± 5.4
Aetiology			
Idiopathic	—	6 (60)	—
Genetic	—	3 (30)	17 (100)
Drug induced	—	1 (10)	—
Genetic testing			
Positive	—	3 (30)	7 (41)
Negative	—	1 (10)	4 (24)
Not done	—	6 (60)	6 (35)
Echocardiographic Findings			
LV systolic dysfunction	0 (0)	10 (100)	0 (0)
LV diastolic dysfunction	0 (0)	—	17 (100)
Past medical history	—		
Hypertension	0	1 (10)	2 (12)
Ischaemic heart disease	0	2 (20)	1 (6)
Hypercholesterolaemia	0	2 (20)	0
Atrial fibrillation/flutter	0	1 (10)	2 (12)
Cerebrovascular disease	0	1 (10)	0
Diabetes mellitus	0	1 (10)	0
Medications			
Antiplatelet therapy	0	5 (50)	2 (12)
β-Blocker therapy	0	10 (100)	8 (47)
ACE inhibitor/ARB therapy	0	6 (60)	6 (35)
MRA therapy	0	10 (100)	0
Statin therapy	0	5 (50)	2 (12)
Anticoagulation therapy	0	0	0
Smoking status			
Non-smoker	18	6 (60)	13 (76)
Ex-smoker	2	3 (30)	4 (24)
Current smoker	0	1 (10)	0

n (%) or mean ± standard deviation.

LV, left ventricular; ACE, angiotensin-converting enzyme; ARB, angiotensin receptor blocker; MRA, mineralocorticoid receptor antagonist.

extracellular volume fraction ($P = 0.0002$ and $P < 0.0001$ respectively, Table 2).

Administration of manganese dipyridoxyl diphosphate was well tolerated by all participants, with a mean infusion time of 8 min. No adverse events or side-effects were recorded by 7 days of follow-up in any participant. There were no changes in ECG variables, heart rate, or blood pressure during infusion of manganese dipyridoxyl diphosphate (Supplementary data online, Figure S3, all $P > 0.1$).

Patients with non-ischaemic dilated cardiomyopathy

In comparison with healthy volunteers, patients with dilated cardiomyopathy had lower ejection fraction and higher cardiac

volumes (Table 2). Native myocardial T1 was higher in patients with non-ischaemic dilated cardiomyopathy (1204 ± 70 vs. 1123 ± 36 ms; Figure 1). During manganese dipyridoxyl diphosphate infusion, myocardial T1 values demonstrated a rapid initial descent followed by a gradual and sustained reduction that was similar to the myocardium of healthy volunteers. However, mean reductions in T1 values were less marked in patients with dilated cardiomyopathy [mean reduction 257 ± 45 (21%) vs. 288 ± 34 (26%) ms, ANCOVA $P = 0.03$], resulting in higher T1 values at 40 min (948 ± 57 vs. 834 ± 28 ms, ANCOVA $P = 0.0011$; Figure 2).

Kinetic modelling demonstrated a lower rate of myocardial manganese uptake in patients with dilated cardiomyopathy compared with healthy volunteers (mean K_i 19 ± 4 and 23 ± 4 mL/100 g/min,

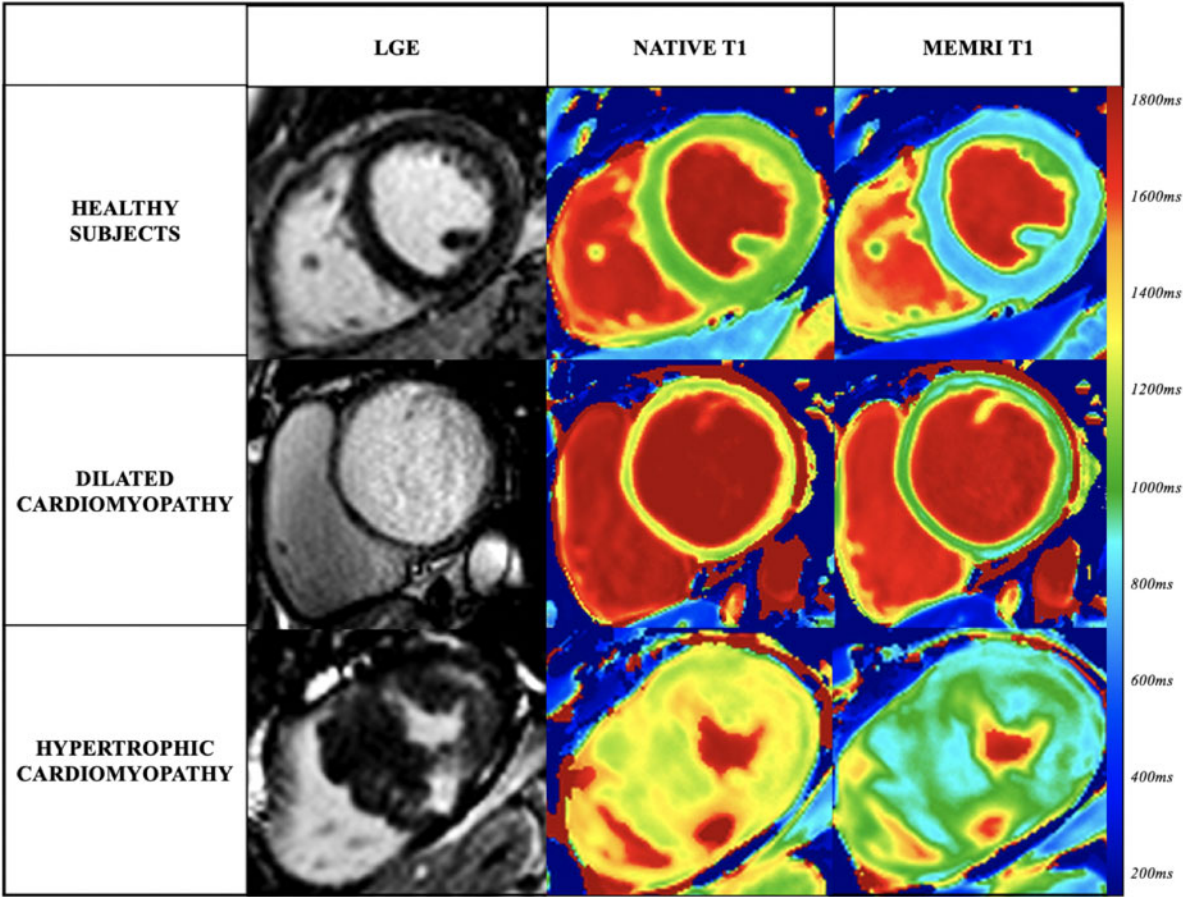

Figure 1 Late gadolinium enhanced, native T1 and manganese-enhanced magnetic resonance imaging in healthy volunteers and patients with non-ischaemic cardiomyopathy. Representative late gadolinium enhancement, native and manganese-enhanced magnetic resonance imaging T1 mapping in (A) healthy volunteer, (B) patient with dilated cardiomyopathy, and (C) patient with hypertrophic cardiomyopathy following manganese dipyridoxyl diphosphate infusion.

Detection of myocardial fibrosis with late gadolinium enhancement and global measures of cardiac performance, such as left ventricular ejection fraction, can help in monitoring disease and prognostication.²⁷ However, subtle myocyte dysfunction is difficult to detect and could be beneficial in highlighting patients who are at risk of deteriorating left ventricular function: a feature which is associated with poor cardiac outcomes.²⁸ In the present study, manganese-enhanced magnetic resonance imaging detected altered manganese uptake reflecting abnormal calcium handling in patients with severe phenotypes of non-ischaemic cardiomyopathy. Manganese-enhanced magnetic resonance imaging therefore has potential to go beyond myocardial fibrosis imaging and identify subclinical changes in calcium handling, a feature that could also be utilized in the early detection of patients who are at risk of heart failure prior to developing symptoms or signs of overt left ventricular dysfunction. This needs to be confirmed in future studies across a range of clinical phenotypes of cardiac disease.

In patients with hypertrophic cardiomyopathy, the left ventricular ejection fraction was preserved or supranormal with diastolic dysfunction seen in all cases. Despite this, myocardial

manganese-enhanced magnetic resonance imaging T1 and native T1 were higher in regions of hypertrophy without discrete late gadolinium enhancement. The rate of manganese influx into pathologically hypertrophied myocardium was reduced. This indicates the presence of abnormal myocardial calcium handling in hypertrophied myocardium with predominantly diastolic impairment. Diastolic dysfunction in hypertrophic cardiomyopathy is multifactorial, and includes prolonged and disordered ventricular relaxation, decreased chamber compliance, and abnormal calcium cycling.²⁹ Increases in calcium entry through L-type calcium channels combined with reduced calcium extrusion and lower sarcoplasmic reticulum calcium adenosine triphosphatase expression result in elevated intracellular calcium concentration. Furthermore, dysfunctional calcium handling appears to precede alterations in metabolic activity³⁰ and is associated with an increased risk of arrhythmogenesis.³¹ As such, manganese-enhanced magnetic resonance could be used to detect the earlier signs of altered calcium handling, a surrogate marker of disease progression and prognostication.³²

In patients with hypertrophic cardiomyopathy, the recovery of myocardial T1 values within dense regions of severe fibrosis was



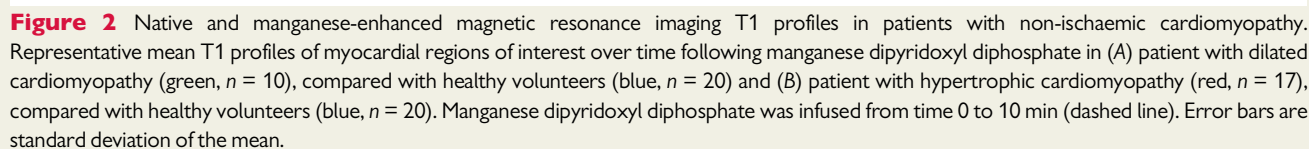

What are the clinical implications of our findings? In this study, we have undertaken manganese-enhanced magnetic resonance imaging T1 mapping in two populations of non-ischaemic cardiomyopathies and have demonstrated its ability to detect and to quantify altered myocardial calcium handling over and above existing methods of identifying myocardial fibrosis. This is not specific to non-ischaemic cardiomyopathies and could potentially be used to assess a wider range of cardiomyopathy phenotypes, although this has yet to be established. As expected, manganese-enhanced magnetic resonance imaging correlated with a range of left ventricular ejection fraction suggesting it has potential to track and to quantify more subtle gradations of myocardial dysfunction. Late-gadolinium enhancement and extracellular volume fraction imaging relies on abnormal tissue structure to identify regions of pathological myocardium. The ability of manganese-enhanced magnetic resonance imaging to detect altered calcium handling over time and quantify cellular myocardial function directly may transform our ability to assess myocardial function directly, enabling early detection, prognostication and assessment of



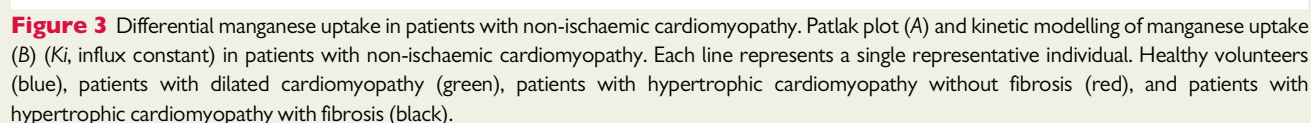

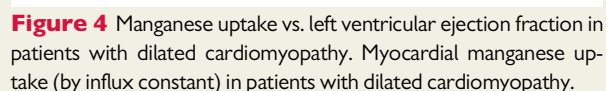

cardiomyopathies, such as stress cardiomyopathy and myocarditis, is a crucial next step to further our understanding of calcium dysfunction seen in the acute and chronic setting.

Our study has several limitations that should be considered. First, there have been prior concerns regarding toxicity as well as current lack of a marketed formulation of manganese. The chelated form used here retains the necessary properties for intracellular myocardial imaging whilst cardiac function remains uncompromised as demonstrated by the absence of haemodynamic or arrhythmic effects in published safety data.^{40,41} Furthermore, we anticipate that the availability of such agents will increase following continued demonstration of its clinical and research utility. Secondly, calcium channel antagonists and digoxin reduce uptake of manganese dipyrroxy diphosphate and as a result these medications were excluded. However, patients were maintained on other cardiac medications including β -blocker, angiotensin converting enzyme inhibitor, mineralocorticoid receptor antagonist, statin, and anti-platelet therapies. We cannot exclude an effect of these medications on our findings but in our previous work in patients with acute myocardial infarction, concomitant use of these medications did not influence manganese uptake in the myocardium remote from the site of infarction.²³ Thirdly, as a proof-of-concept study, the sample size is small, reflecting absence of prior data in this area on which to base accurate power calculations as the variance was unknown. Data from this study will facilitate ongoing and future studies to confirm the translational potential of this approach. Finally, we cannot rule out that calcium handling deteriorates with age and the fact that control subjects were younger than those

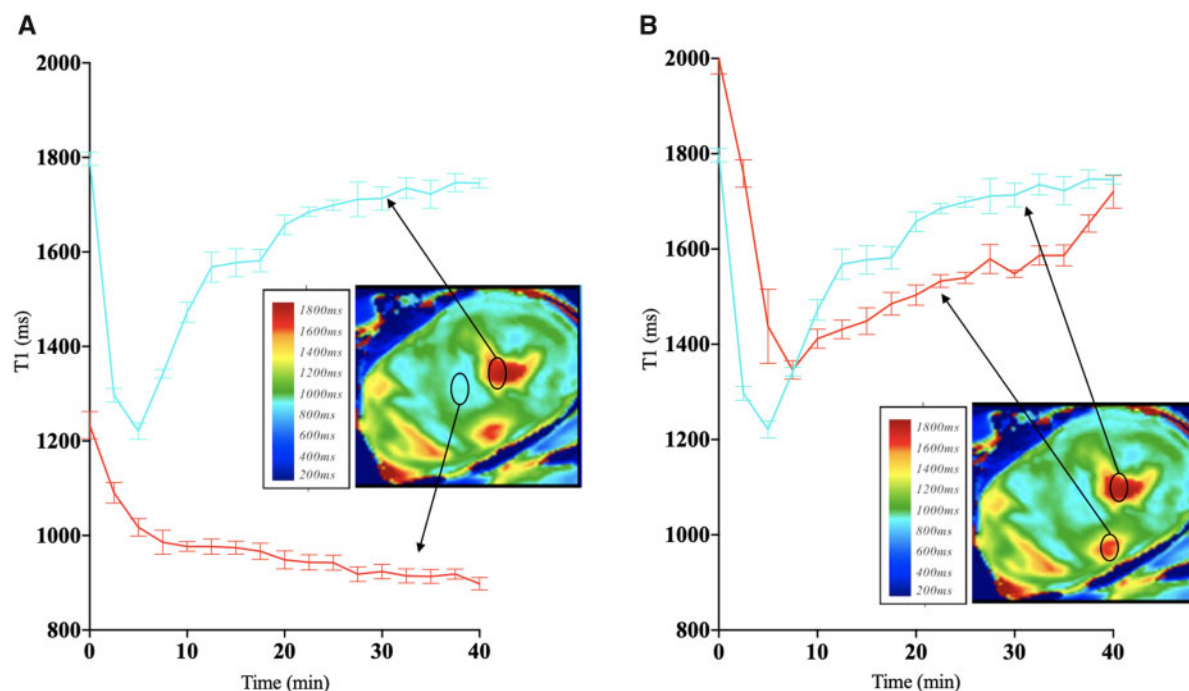

Figure 5 Manganese-enhanced magnetic resonance imaging in patients with hypertrophic cardiomyopathy. Representative manganese-enhanced magnetic resonance imaging T1 mapping image and T1 profile in a patient with hypertrophic cardiomyopathy in (A) hypertrophied myocardium without fibrosis (red), compared with blood pool (light blue) and (B) in hypertrophied myocardium with fibrosis (red), compared with blood pool (light blue). Manganese dipyridoxyl diphosphate was infused from time 0 to 10 min (dashed line). Error bars are standard deviation of the mean.

with cardiomyopathy could explain some of the observed reductions in manganese uptake. However, we found no correlation between age and manganese uptake in the healthy volunteers or our individual patient cohorts (data not shown).

Conclusion

We have described the first proof-of-concept T1 mapping study of manganese-enhanced magnetic resonance imaging in patients with non-ischaemic cardiomyopathy. Using kinetic modelling, we have shown that manganese-enhanced magnetic resonance imaging can detect dysfunctional myocardial calcium handling and can directly distinguish normal from pathological myocardium. We believe that manganese-enhanced magnetic resonance imaging holds major promise for the detection and monitoring of disease progression in non-ischaemic cardiomyopathy, with the potential for early intervention, tracking of response to therapy, and overall prognostication. Finally, its application to other areas of disease, such as reversible cardiomyopathies or detection of sub-clinical cardiomyopathies, warrants further investigation.

Supplementary data

Supplementary data are available at *European Heart Journal - Cardiovascular Imaging* online.

Acknowledgements

Grateful acknowledgements are made to Siemens Healthineers for provision of the WIP used in this study and the Edinburgh Imaging Facility radiographers.

Data availability

The data underlying this article may be shared on reasonable request to the corresponding author.

Funding

This work and N.B.S., T.S., A.H.B., G.S.G., M.R.D., and D.E.N. were supported by the British Heart Foundation (FS/17/19/32641, FS/14/78/31020, CH/09/002, RG/16/10/32375, and RE/18/5/34216). T.S. was supported by MRC (MR/T029153/1). GM was supported by a NIHR research professorship (RP-2017-08-ST2-007). D.E.N. was the recipient of a Wellcome Trust Senior Investigator Award (WT103782AIA). The Edinburgh Clinical Research Facilities and Edinburgh Imaging facility was supported by the National Health Service Research Scotland (NRS) through National Health Service Lothian Health Board.

Conflict of interest: D.E.N. and S.I.S. hold unrestricted educational grants from Siemens Healthineers.

References

1. Wu AH. Management of patients with non-ischaemic cardiomyopathy. *Heart* 2007;**93**:403–8.
2. Japp AG, Gulati A, Cook SA, Cowie MR, Prasad SK. The diagnosis and evaluation of dilated cardiomyopathy. *J Am Coll Cardiol* 2016;**67**:2996–3010.

3. Halliday BP, Gulati A, Ali A, Guha K, Newsome S, Arzanauskaitė M et al. Association between midwall late gadolinium enhancement and sudden cardiac death in patients with dilated cardiomyopathy and mild and moderate left ventricular systolic dysfunction. *Circulation* 2017;**135**:2106–15.
4. Assomull RG, Shakespeare C, Kalra PR, Lloyd G, Gulati A, Strange J et al. Role of cardiovascular magnetic resonance as a gatekeeper to invasive coronary angiography in patients presenting with heart failure of unknown etiology. *Circulation* 2011;**124**:1351–60.
5. Reza N, Musunuru K, Owens AT. From hypertrophy to heart failure: what is new in genetic cardiomyopathies. *Curr Heart Fail Rep* 2019;**16**:157–67.
6. Dass S, Suttie JJ, Piechnik SK, Ferreira VM, Holloway CJ, Banerjee R et al. Myocardial tissue characterization using magnetic resonance noncontrast T1 mapping in hypertrophic and dilated cardiomyopathy. *Circ Cardiovasc Imaging* 2012;**5**:726–33.
7. Swoboda PP, McDiarmid AK, Page SP, Greenwood JP, Plein S. Role of T1 mapping in inherited cardiomyopathies. *Eur Cardiol Rev* 2016;**11**:96–101.
8. Hinojar R, Varma N, Child N, Goodman B, Jabbour A, Yu CY et al. T1 mapping in discrimination of hypertrophic phenotypes: hypertensive heart disease and hypertrophic cardiomyopathy: findings from the international T1 multicenter cardiovascular magnetic resonance study. *Circ Cardiovasc Imaging* 2015;**8**:e003285.
9. Swoboda PP, McDiarmid AK, Erhayem B, Broadbent DA, Dobson LE, Garg P et al. Assessing myocardial extracellular volume by T1 mapping to distinguish hypertrophic cardiomyopathy from athlete's heart. *J Am Coll Cardiol* 2016;**67**:2189–90.
10. Spath NB, Lilburn DML, Gray GA, Page LM, Le Papanastasiou G, Lennen RJ et al. Manganese-enhanced T1 mapping in the myocardium of normal and infarcted hearts. *Contrast Media Mol Imaging* 2018;**2018**:1–13.
11. Skjöld A, Amundsen BH, Wiseth R, Støylen A, Haraldseth O, Larsson HBW et al. Manganese dipyriddyoxyl-diphosphate (MnDPDP) as a viability marker in patients with myocardial infarction. *J Magn Reson Imaging* 2007;**26**:720–7.
12. Spath N, Tavares A, Gray GA, Baker AH, Lennen RJ, Alcaide-Corral CJ et al. Manganese-enhanced T1 mapping to quantify myocardial viability: validation with 18F-fluorodeoxyglucose positron emission tomography. *Sci Rep* 2020;**10**(1):2018.
13. Toft KG, Hustvedt SO, Grant D, Martinsen I, Gordon PB, Friisk GA et al. Metabolism and pharmacokinetics of MnDPDP in man. *Acta Radiol* 1997;**38**:677–89.
14. Wang C, Gordon PB, Hustvedt SO, Grant D, Tufte Sterud A, Martinsen I et al. MR imaging properties and pharmacokinetics of MnDPDP in healthy volunteers. *Acta Radiol* 1997;**38**:665–76.
15. Du C, MacGowan GA, Farkas DL, Koretsky AP. Calibration of the calcium dissociation constant of Rhod2 in the perfused mouse heart using manganese quenching. *Cell Calcium* 2001;**29**:217–27.
16. Massaad CA, Pautler RG. Manganese-enhanced magnetic resonance imaging (MEMRI). *Methods Mol Biol* 2011;**711**:145–74.
17. Spath N, Tavares A, Gray GA, Baker AH, Lennen RJ, Alcaide-Corral CJ et al. Manganese-enhanced T1 mapping to quantify myocardial viability: validation with 18F-fluorodeoxyglucose positron emission tomography. *Sci Rep* 2020;**10**:2018.
18. Elliott P, Andersson B, Arbustini E, Bilinska Z, Cecchi F, Charron P et al. Classification of the cardiomyopathies: a position statement from the European Society of Cardiology working group on myocardial and pericardial diseases. *Eur Heart J* 2007;**29**:270–6.
19. Nagueh SF, Smiseth OA, Appleton CP, Byrd BF, Dokainish H, Edvardsen T et al. Recommendations for the evaluation of left ventricular diastolic function by echocardiography: an update from the American Society of Echocardiography and the European Association of Cardiovascular Imaging. *Eur Heart J Cardiovasc Imaging* 2016;**29**:277–314.
20. Papanastasiou G, Williams MC, Kershaw LE, Dweck MR, Alam S, Mirsadraee S et al. Measurement of myocardial blood flow by cardiovascular magnetic resonance perfusion: comparison of distributed parameter and Fermi models with single and dual bolus. *J Cardiovasc Magn Reson* 2015;**17**:.
21. Skjöld A, Kristoffersen A, Vangberg TR, Haraldseth O, Jynge P, Larsson HBW. An apparent unidirectional influx constant for manganese as a measure of myocardial calcium channel activity. *J Magn Reson Imaging* 2006;**24**:1047–55.
22. Logan J. Graphical analysis of PET data applied to reversible and irreversible tracers. *Nucl Med Biol* 2000;**27**:661–70.
23. Spath N, Papanastasiou G, Singh T, Baker A, Janiczek R, McCann G et al. Manganese-enhanced T1 mapping for the detection of viable and stunned myocardium following myocardial infarction. *J Am Coll Cardiol* 2020;**75**(11 Supplement 1):1567.
24. Meyer M, Schillinger W, Pieske B, Holubarsch C, Heilmann C, Posival H et al. Alterations of sarcoplasmic reticulum proteins in failing human dilated cardiomyopathy. *Circulation* 1995;**92**:778–84.
25. Hasenfuss G, Pieske B. Calcium cycling in congestive heart failure. *J Mol Cell Cardiol* 2002;**41**:690–708.
26. Ren J, Gintant GA, Miller RE, Davidoff AJ. High extracellular glucose impairs cardiac E-C coupling in a glycosylation-dependent manner. *Am J Physiol - Hear Circ Physiol* 1997;**273**:H2876–H2883.
27. Kwong RY, Ge Y, Steel K, Bingham S, Abdullah S, Fujikura K et al. Cardiac magnetic resonance stress perfusion imaging for evaluation of patients with chest pain. *J Am Coll Cardiol* 2019;**74**:1741–55.
28. Nabeta T, Inomata T, Ishii S, Yazaki M, Fujita T, Iida Y et al. Dilated cardiomyopathy with re-worsening left ventricular ejection fraction. *Heart Vessels* 2019;**34**:95–103.
29. Geske JB, Ommen SR, Gersh BJ. Hypertrophic cardiomyopathy: clinical update. *JACC Hear Fail* 2018;**6**:364–75.
30. Kenny HC, Abel ED. Heart failure in type 2 diabetes mellitus. *Circ Res* 2019;**124**:121–41.
31. Coppini R, Ferrantini C, Mugelli A, Poggessi C, Cerbai E. Altered Ca²⁺ and Na⁺ homeostasis in human hypertrophic cardiomyopathy: implications for arrhythmogenesis. *Front Physiol* 2018;**9**:1391.
32. Viola HM, Hool LC. Impaired calcium handling and mitochondrial metabolic dysfunction as early markers of hypertrophic cardiomyopathy. *Arch Biochem Biophys* 2019;**655**:166–74.
33. Toft KG, Kindberg GM, Skotland T. Mangafodipir trisodium injection, a new contrast medium for magnetic resonance imaging: in vitro metabolism and protein binding studies of the active component MnDPDP in human blood. *J Pharm Biomed Anal* 1997;**15**:983–8.
34. Spath NB, Thompson G, Baker AH, Dweck MR, Newby DE, Semple SIK. Manganese-enhanced MRI of the myocardium. *Heart* 2019;**105**:1695–700.
35. Jiang Y, Zheng W. Cardiovascular toxicities upon manganese exposure. *CT* 2005;**5**:345–54.
36. Sutcliffe RP, Lewis D, Kane PA, Portmann BC, O'Grady JG, Karani JB et al. Manganese-enhanced MRI predicts the histological grade of hepatocellular carcinoma in potential surgical candidates. *Clin Radiol* 2011;**66**:237–43.
37. US Food and Drug Administration (FDA): teslascan (mangafodipir trisodium), 2002. <https://www.accessdata.fda.gov/scripts/cder/daf/index.cfm?event=overview.process&ApplNo=020652> (June 2020, date last accessed).
38. European Medicines Agency: teslascan (mangafodipir): EPAR summary for the public, 2012. <https://www.ema.europa.eu/en/medicines/human/EPAR/teslascan> (June 2020, date last accessed).
39. Federle MP, Chezmar JL, Rubin DL, Weinreb JC, Freeny PC, Semelka RC et al. Safety and efficacy of mangafodipir trisodium (MnDPDP) injection for hepatic MRI in adults: results of the U.S. multicenter phase III clinical trials (safety). *J Magn Reson Imaging* 2000;**12**:186–97.
40. Marti-Bonmati L, Fog AF, Beeck BO, de Kane P, Fagertun H. Safety and efficacy of mangafodipir trisodium in patients with liver lesions and cirrhosis. *Eur Radiol* 2003;**13**:1685–92.
41. Jynge P, Brurok H, Asplund A, Towart R, Refsum H, Karlsson JOG. Cardiovascular safety of MnDPDP and MnCl₂. *Acta Radiol* 1997;**38**:740–9.